Immunohistochemical detection of the expression of the cell adhesion molecules ICAM-1 & VCAM-1 in Pyogenic granuloma

Dr. Wasan Hamdi Younis B.D.S., M.Sc., Ph.D.*

Dr. Natheer H.Al-Rawi. B.D.S., M.Sc., Ph.D.

Dr. Aml Hindi Al-Falahi B.Sc., M.Sc., Ph.D.**

Abstract

Pyogenic granuloma is a relatively common benign vascular lesion of the oral mucosa & skin whose exact cause is unknown. The study of the expression of cell adhesion molecules (ICAM-1 & VCAM-1) in oral pyogenic granuloma was performed.

Fifteen formalin- fixed, paraffin-embedded oral pyogenic granuloma were studied using LSAB/HRP immunohistochemical technique.

Mild to moderate expressions of cell adhesion molecules was demonstrated among different cell types of pyogenic granuloma suggesting that inflammatory response of gingival tissue against oral antigens (gram negative bacteria) may play a major role in inflammatory neovasculairization & hence pathogenesis of pyogenic granuloma.

Keywords: Cell adhesion molecules, ICAM-1, VCAM-1, Pyogenic granuloma

Introduction

Pyogenic granuloma is a relatively common benign vascular lesion of the oral mucosa & skin whose exact cause is unknown. The misnamed entity is neither infectious nor granulomatous ¹.

Pyogenic granuloma is now thought to represent exuberant tissue response to local irritation or trauma ². The lesion usually occurs in children & young adults as a solitary glistening red papule or nodule that is prone to bleeding & ulceration ³.

Prominent capillary growth in hyper plastic granulation tissue is characteristic histopathologically in pyogenic granuloma ⁴.

Cell adhesion molecules were simply the glue of life, the stuff that served to hold cells, ligaments & everything else together. They play role in every aspect of human biology from the embryo where they are crucial

for tissue & organ development, to the adult where they act as traffic signals to direct the actions of immune-system cells in wound healing, inflammation, cancer & even AIDS ⁵.

ICAM-1(intercellular adhesion molecules) a membrane-bound is molecules belonging the Igto superfamily that involved are immune reaction ICAM-1 expressed or induced by inflammatory mediators on many cell types, including endothelial cells, epithelial cells, keratinocytes, synovial cells, lymphocytes & monocytes ^{7,8}. The soluble form of ICAM-1 is regarded as a useful parameter in the diagnosis & monitoring of various inflammatory, neoplastic & immune disorders ⁹.

VCAM-1(vascular cell adhesion molecules) are a transmembrane glycoprotein belonging to the Igsuperfamily & are expressed on the

^{*} Assistant Professor, Department of Oral diagnosis, College of Dentistry, University of Baghdad.

^{**} Lecturer, Institute of Medical Technology 3

surface of mononuclear cells (monocytes, T-cells & eosinophils) 10,11 il i.Its expression on endothelial cells been shown to increase adhesiveness & migration of activated mononuclear cell ¹³.

ICAM-1 & VCAM-1 had been shown to play an important role in pathogenesis & development periodontal diseases ¹⁴, odontogenic keratocyst & ameloblastoma ¹⁵, but no one up to our knowledge had studied their expression & role in other common oral lesions like pyogenic granuloma.

The aim of this paper is to study the expression of ICAM-1 & VCAM-1 in pyogenic granuloma & to investigate their relationship with major cell components of oral pyogenic granuloma.

Materials and Method

Fifteen cases of oral pyogenic granuloma routinely fixed & embedded in paraffin samples were retrieved from the files of the department of oral diagnosis/college of Dentistry/Baghdad University. Two cases were not included in the study due to its bad processing. After rehydration step, antigen retrieval of 5 µm sections of formalin-fixed. paraffin-embedded tissue includes the placement of the sections in autoclave for 3 minutes at 121°C.was carried out.

streptavidin-biotin The labeled (LSAB) method was performed according the manufacture's to instructions. The HRP (horse raddish peroxidase) detection system was applied using primary monoclonal antibody against ICAM-1 & VCAM-1 (mouse monoclonal anti-human clone 6.5Bs & 1.3C3 Dakocytomation, USA) for 30 minutes after quenching of endogenous peroxidase by peroxidase blocking agent, followed by the application of secondary biotinylated

antibodies (biotin labeled goat antirabbit & goat anti-mouse immunoglobulin in phosphate buffer saline "PBS") which were incubated minutes, well 30 as diaminobenzidien 30 (DAB) for minutes as chromogen. Finally, the sections were washed in distilled water counterstained with Hematoxylin. Sections incubated in phosphate buffer saline instead primary antibody were used negative controls & normal tonsillar tissue were used as positive control. The staining intensity was evaluated according to the immunoreactivitystaining score, first introduced by Remmele & co-workers ¹⁶, based on the semi quantitative scoring of cell staining as follows: grade (-), no staining; grade 1 (+), mild but definite staining; grade 2 (++), moderate staining; grade 3 (+++), strong staining.

Statistical analysis was performed using a computer software package, SPSS version 10 (SPSS Chicago,IL) p≤ 0.05 was considered statistically significant.

Results

The expression of ICAM-1 VCAM-1 in pyogenic granuloma specimens was detected by immunohistochemistry. The percentage of stained cells for ICAM-1 VCAM-1 in epithelial inflammatory cells & endothelial cells are shown in table (1).

ICAM-1:

The majority of epithelial cells expressed mild to moderate ICAM-1 activity (41-47%), while inflammatory cells (mononuclear cells) expressed moderate to strong ICAM-1 activity the other (38.4%),on hand endothelial cells expressed moderate ICAM-1 activity (53.8%).(figure 1)

VCAM-1:

Epithelial cells showed fluctuation in staining pattern between the scores for VCAM-1, while inflammatory cells expressed mild to moderate VCAM-1 activity (38.46%),unexpectedly, majority of endothelial cells exhibits mild VCAM-1 expression (69.2%).(figure 2).

Total ICAM-1 expression epithelial cells, inflammatory cells & endothelial cells showed a significant difference among cell types, whereas VCAM-1 expression did not show any significant differences among different cell types (table 2).

Chi square test was applied on each cell to measure the staining difference between ICAM-1 & VCAM-1, table (3) showed a non significant statistical difference between them in epithelial cells & inflammatory cells, whereas a difference significant observed between the two markers in endothelial cells.

Discussion

The development of an inflammatory response involves coordinated & sequential adhesive interaction between leukocytes & endothelial cells that are manifested as leukocyte rolling, adherence migration ¹⁷. ICAM-1 & VCAM-1, both are members of immunoglobulin gene super family; appear to mediate the firm adherence & emigration of leukocytes across endothelial cell monolayer ¹⁸. These findings have led investigators to invoke the role of ICAM-1 & VCAM-1 in pathogenesis of acute & chronic inflammatory performed diseases. Studies monolayers of cultured endothelial cells have revealed that ICAM-1 & to a lesser extent VCAM-1 constitutively expressed on these cells ^{19,20}. Our results revealed that ICAM-1

expressed was strongly on inflammatory cells & to a lesser extent in endothelial cells & the least expression on epithelial cells pyogenic granuloma. The weak ICAM-1 expression in epithelial cells may be due to small population of responsive presenting (antigen (keratinocytes) that responds to oral antigens to induce inflammatory response.

Regarding VCAM-1, it was shown that marked (6fold) increase endothelial VCAM-1 expression is constitutively associated with active inflammation ²⁰, ²¹. Frenette & Wagner ²², Crooke et al ²³ all demonstrated that VCAM-1 is not a constitutive adhesion molecule of human umbilical vein endothelial cells but is inducible by TNF- α & IL-1. TNF is produced by macrophages as a consequence of lipopolysaccharide release from gram negative bacteria since (LPS) is a major component of their cell walls ^{24,25}.TNF production up-regulate VCAM-1 expression which play an important role in regulation movement of leukocytes from the blood to the foci of inflammation. Our study revealed a weak expression in endothelial cells of majority pyogenic granuloma cases suggesting that this lesion is toward involution where acute inflammation is subsided and inflammatory mediators (like IL-1 & TNF) were vanished.

abovementioned From all the observations, one can conclude that inflammatory response of gingival tissue against oral antigens (gram negative bacteria) may play a major role in pathogenesis of pyogenic granuloma. Furthermore ICAM-1& VCAM-1 expression can be used as reliable markers for inflammatory neovasculairization that can be used as a marker to measure micro -vessel density due to inflammatory reasons & marker to differentiate

inflammatory granuloma pyogenic from other developmental vascular lesions.

References

- 1- Vilmann A, Vilman P, Vilman H. Pyogenic granuloma: Evaluation of oral conditions.Br.J. Oral Maxillofac.Surg.1986;24:376-82.
- 2- Neville BW, Damm DD, Allen CM & Bouquot JE. Oral & Maxillofacial Pathology. 2nd Ed.Saunders Company, 2005;371-72.
- 3- Patrice SJ, Wiss K, Mulliken JB. Pyogenic granuloma (Lobular Capillary hemangioma): a clinico pathologic study of 178 cases. Pediatric Dent.1991;8:267-
- 4- Yuan K, Jin YT, Lin MT: Expression of Tie-2, angiopoietin -1, angiopoietin-2, ephrinB2 & ephrin B4 in pyogenic granuloma of human gingival implicates their roles in inflammatory angiogenesis. J.Periodontal Res.2000;35(3):165-71.
- 5- Springer T: Adhesion receptors of the immune system. Nature 1990; 346:425-34.
- 6- Madden D: The three dimensional structure of peptide-MHC complexes.Annu Rev.Immunol.1995;13:587-622.
- 7- Dusten M, Rothlein R,Bhan A, Dinarello C & Springer T: Induction by IL-1 & IFN γ: tissue distribution, biochemistry & function of a normal adherence molecule (ICAM-1). J.Immunol.1986; 137:245-54.
- 8- Larson M & SpringerT: Structure & function of a natural adhesion molecule Immunol.Review (ICAM-1). 1990;114:181-217.
- 9- Seth R, Raymond F & Makgada M: Circulating ICAM-1 isoforms: diagnostic prospects for inflammatory & immune disorders. Lancet 1991; 338:83-84.
- 10- Elices M,Osborn N, Takada Y, Crouse C, Luhowsky S , Hemler M & lobb R: VCAM-1 on activated endothelium interacts with the leukocytes integrin VLA-4 at a site distinct from VLA-4/ fibronectin binding site. Cell 1990; 60: 577-84.
- 11- Almendro N, Bellon T & Rins C: Cloning human platlet endothelial cell adhesion structural & molecule. functional characterization. J. immunol.1996; 12: S411-21.
- 12- Stolpe V, Saag V: Intracellular adhesion molecule-1 .J. Mol. Med. 1996; 74:13-33.
- 13- Thornhill M, Wellicome S, Mahiouz D, Lanchbury J, Kyan-A, Ung U & haskard

- D: Tumor necrosis factor combines with IL-4 or IFN-γ to selectively enhance endothelial cell adhesiveness for T-cell. J. Immunol.1991; 146: 592-6.
- 14- Joe BH, Borke JL, Keskintep M, Hanes PJ, Mailhot JM & Sigh BB: Interleukin-1B regulation of adhesion molecules on human gingival & periodontal ligament fibroblasts. J. Periodontology 2001; 22(7) : 865-870.
- 15- Wang J, Zhong M, Zhang LZ, Wang Y & Wang ZY. Expression of ICAM-1 & VCAM-1 in human ameloblastoma & odontogenic keratocyst. Shanghai Kou Qiang Yi Xue 2003; 12 (4): 273-276 (abstract).
- 16- Remmele W, Hildebrand U, Hienz H A, Klein PJ, Vierbuchen M, Behnken LJ, Heiche B & Scheidt E :Comparative histological, histochemical, immunohistochemical & biochemical studies on estrogen receptors, lectin receptors, and Barr bodies in human breast cancer. Virchows Arch.A Pathol. Anat. Histopathol. 1986; 409: 127-147.
- 17- Panes J & Granger D :Leukocyteendothelial cell interactions: molecular mechanisms & implications gastrointestinal disease. Gastro-Enterology 1998; 114: 1086-90.
- 18- Komatsu S, Berg R, Russel J, Nimura Y & Granger N: Enteric microflora contribute to constitutive ICAM-1 expression on vascular endothelial cells. Am.J. Physiol. Gastrointestinal Liver physiol.2000; 279: G186-191.
- 19- Myers C, Wertheimer S, Schembri-King J, Park T & Wallace R: Induction of ICAM-1 by TNF-α, IL-1β & LPS in human endothelial cells after down-regulation of PKC. Am. J. Physiol. 1992; 262: C57-C64.
- 20- Henseleit U, Steinbrink C, Sunderkotter M, Goebeler M, Roth J, Sorg C: Expression of murine VCAM-1 in vitro & in different models of inflammation in vivo: correlation with emigration of monocytes. Exp. Dermatol. 1994; 3: 249-
- 21- Wong D & Donovini-Zis K: expression of vascular cell adhesion molecule-1 (VCAM-1) by human brain microvessel endothelial cells in primary culture. Microvas. Res. 1995; 49: 325-330.
- 22- Frenette P & Wagner D: Adhesion molecules: Part II: Blood vessels & blood cells. N. Eng.J. Med. 1996; 335:43-45.
- 23- Crook MF, Newby AC & Southgate KM: Expression of intracellular adhesion molecules in human saphenous veins:

- effects of inflammatory cytokines & neointima formation in culture. Atherosclerosis 2000; 150: 33-41.
- 24- Haraldsen G, Kvale D, Lien B, Farstad I & Brandtzaeg P: Cytokine-regulated expression of E-selectin, intercellular adhesion molecule -1 (ICAM-1) & vascular cell adhesion molecules -1
- (VCAM-1) in human intestinal microvascular endothelial cells. J.Immunol. 1996; 156: 2558-65.
- 25- Al-Falahi A: Immunological & Bacteriological study for Iraqi Infertile women.[Ph.D thesis]. Baghdad: University of Nahrain 2006.

Table (1): Percentage of ICAM-1& VCAM-1 expression in different cells of pyogenic granuloma

ICAM-1	Mild (grade 1)	Moderate(grade2)	Severe (grade3)
Epithelial cells	8 (47%)	7 (41%)	2 (12%)
Inflammatory cells	3 (23.07%)	5 (38.46%)	5 (38.46%)
Endothelial cells	4 (30.76%)	7 (53.8%)	2 (15.5%)
VCAM-1	Mild (grade 1)	Moderate(grade2)	Severe (grade3)
Epithelial cells	6 (46.15%)	2 (15.3%)	5 (38.46%)
Inflammatory cells	5 (38.46%)	5 (38.46%)	3 (23.7%)
Endothelial cells	9 (69.2%)	1 (7.6%)	3 (23.7%)

Table (2): Total ICAM-1 & VCAM-1 expression among different cells of pyogenic granuloma

ICAM-1	Mild (grade 1)	Moderate(grade2)	Severe (grade3)
Epithelial cells	8	7	2
Inflammatory cells	3	5	5
Endothelial cells	4	7	2
X^2	9.11		
DF	4	P<0.05	
VCAM-1	Mild (grade 1)	Moderate(grade2)	Severe (grade3)
Epithelial cells	6	2	5 (
Inflammatory cells	5	5	3
Endothelial cells	9	1	3
X^2	5.245		
DF	4	p>0.05	

Table (3): Staining differences among different cells of pyogenic granuloma

Epithelial cells	Mild (grade 1)	Moderate(grade2)	Severe (grade3)
ICAM-1	8	7	2
VCAM-1	6	2	5
X^2	4.17		
DF	2	P>0.05	
Inflammatory cells	Mild (grade 1)	Moderate(grade2)	Severe (grade3)
ICAM-1	3	5	5
VCAM-1	5	5	3
X^2	1		
DF	2	P>0.05	
Endothelial cells	Mild (grade 1)	Moderate(grade2)	Severe (grade3)
ICAM-1	4	7	2
VCAM-1	9	1	3
X^2	6.62		
DF	2	P<0.02	

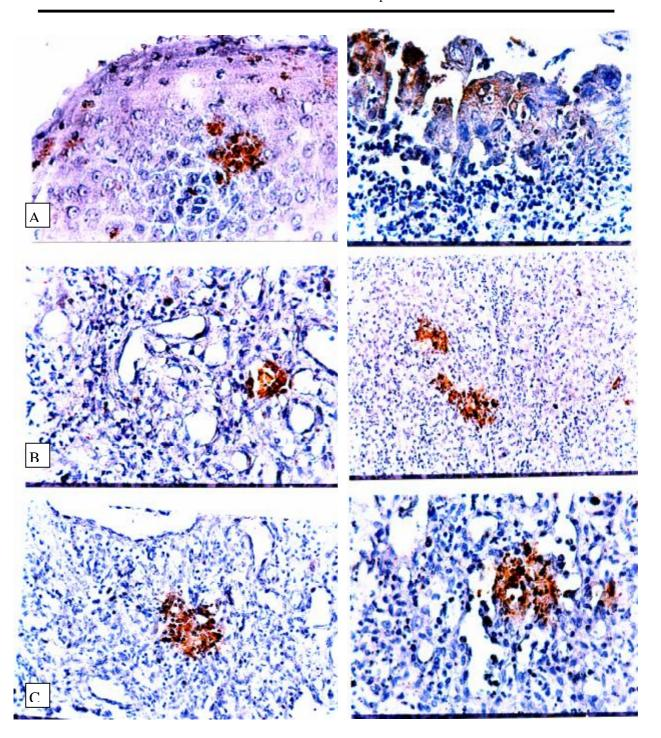

Figure (1): ICAM-1 expression on A-Epithelial cells, B- Inflammatory cells, C- Endothelial cells cells

Figure (2): VCAM-1 expression on A-Epithelial Cells, B- Inflammatory cells, C- Endothelial